

Fig. 1

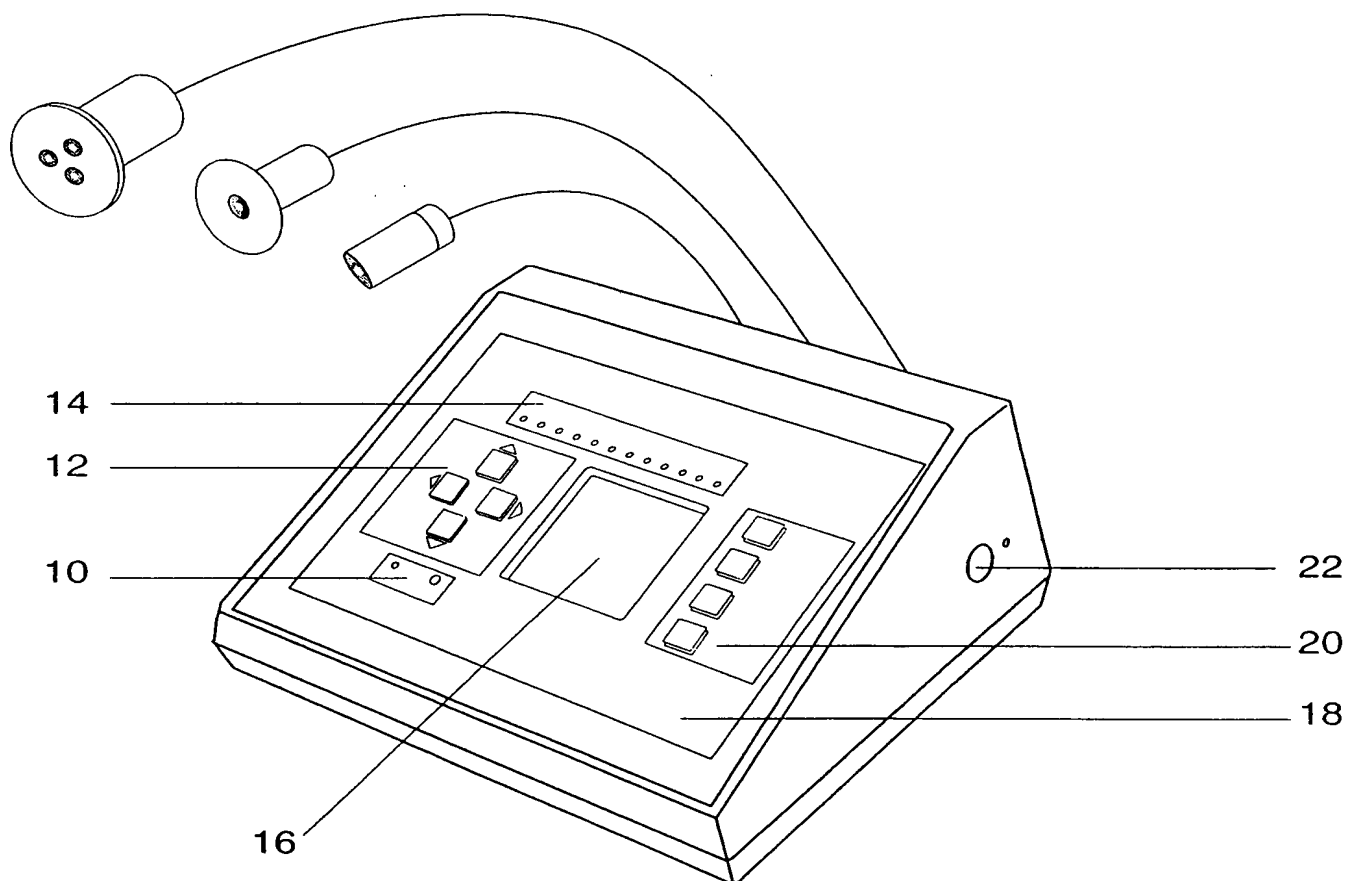

Fig. 2

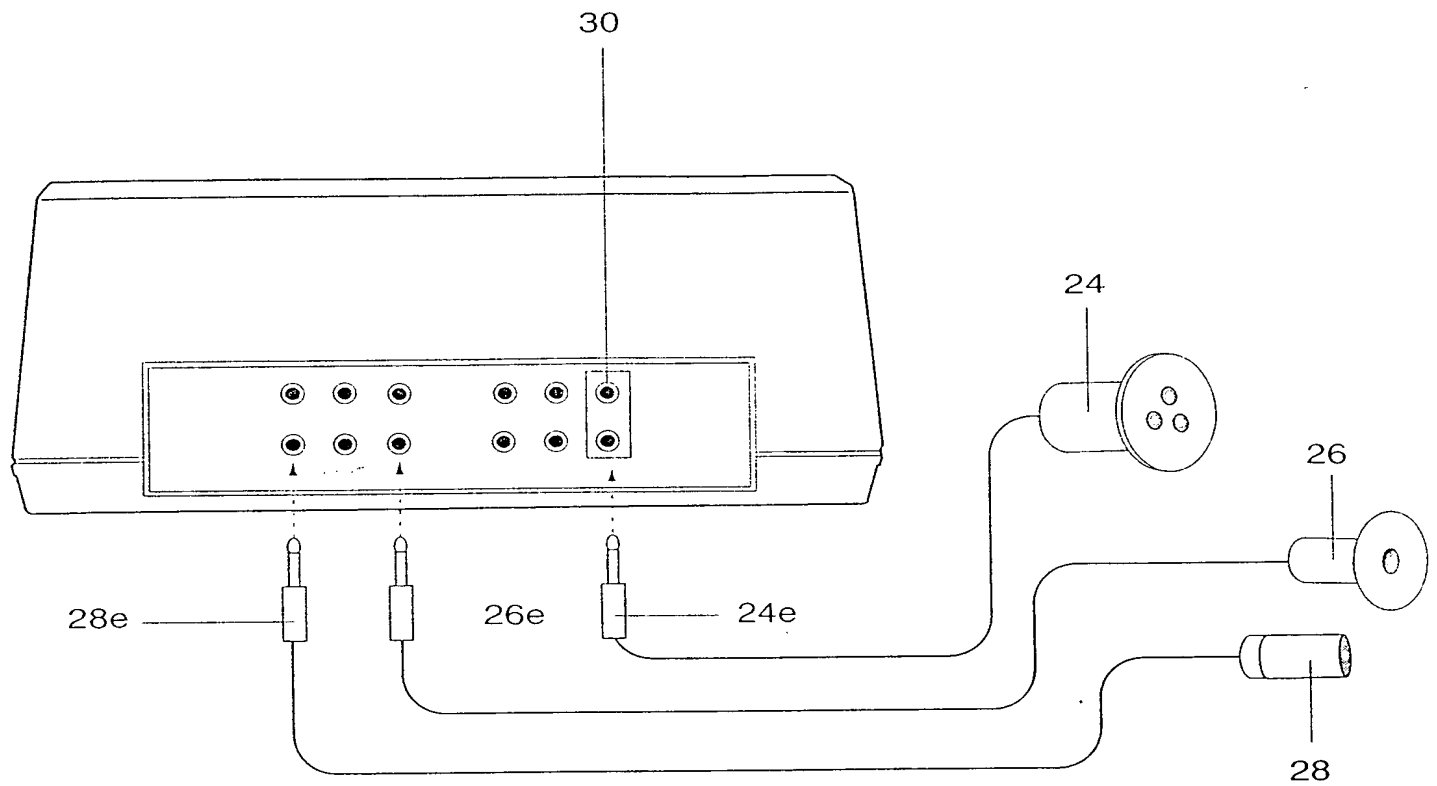

Fig. 3

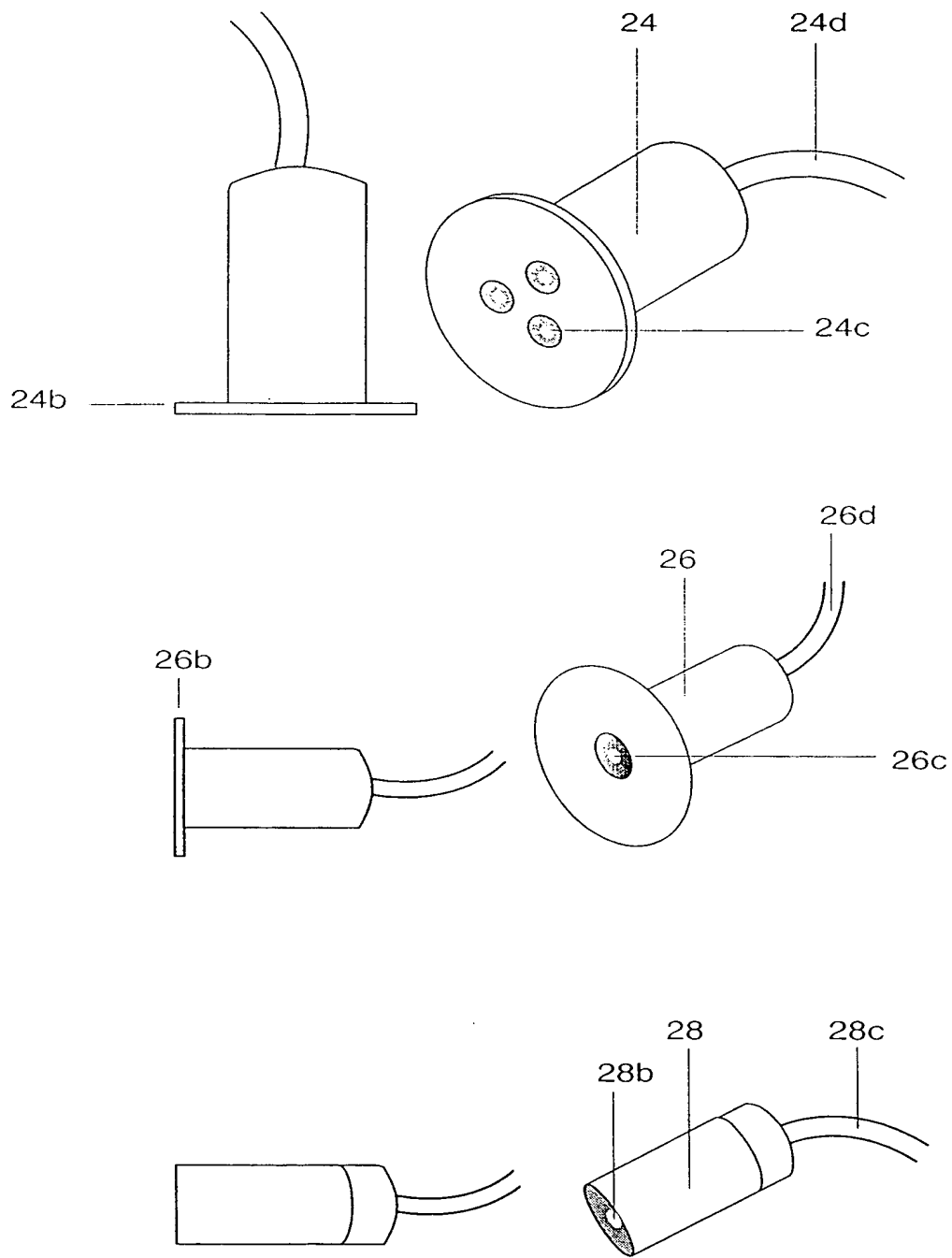

Fig. 4

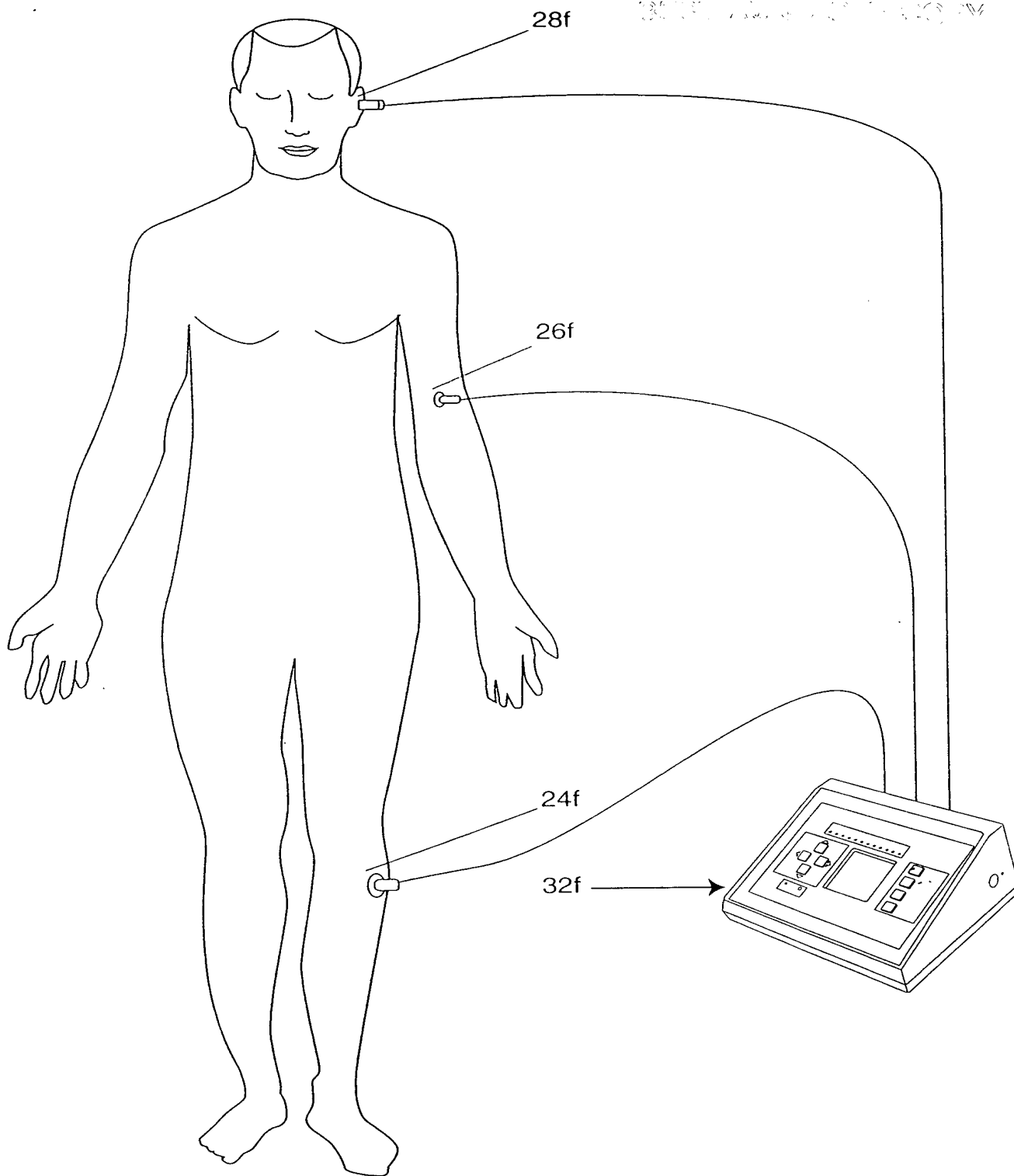

Fig. 5

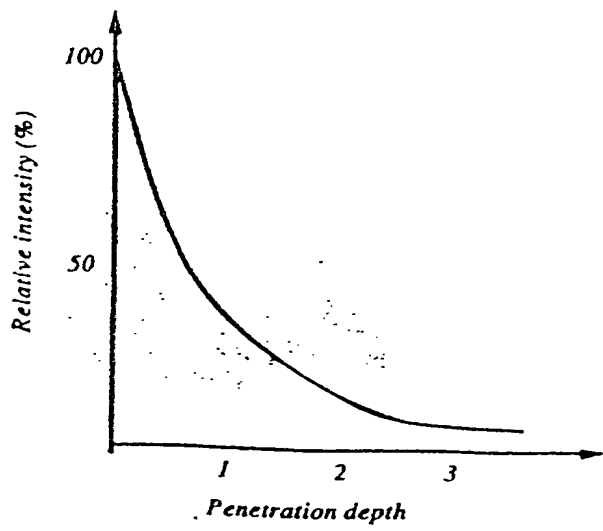

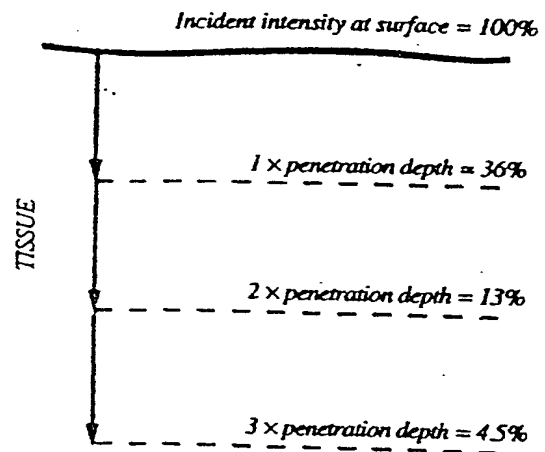

Fig. 6a

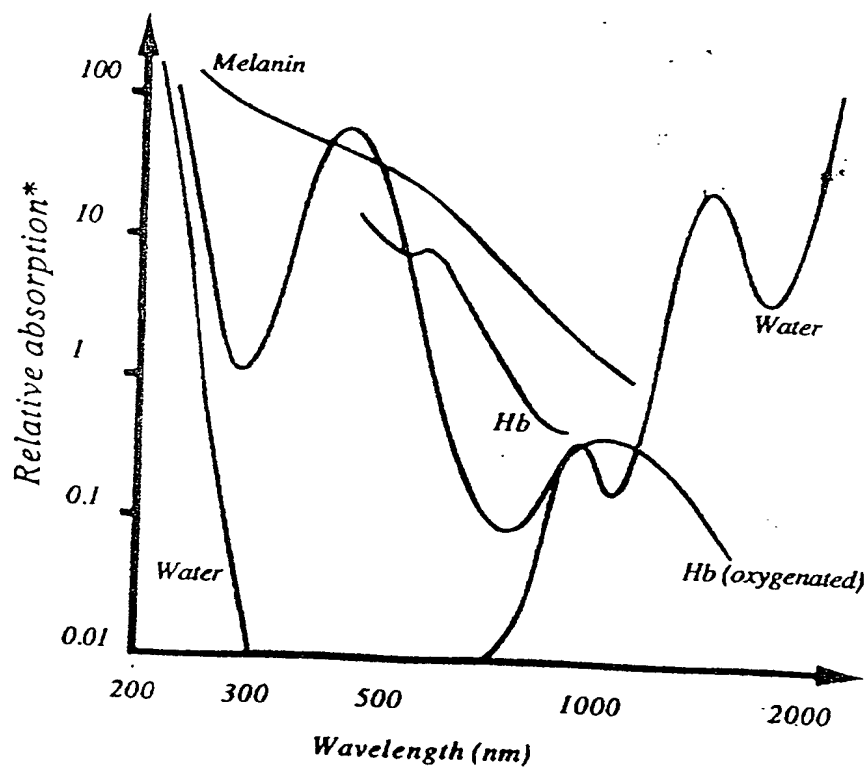

Fig. 6b

Pains in cervical spinal zone caused by
spondylosis(200)



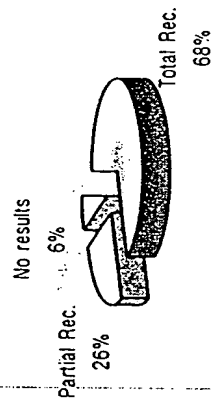

Other troubles of bones, muscles and joints (6440)



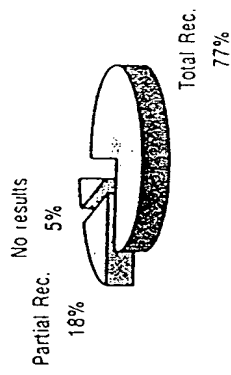

Sinusitis(3822)



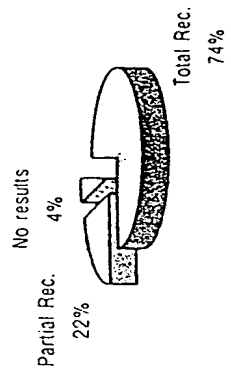

Otitis Media (46)



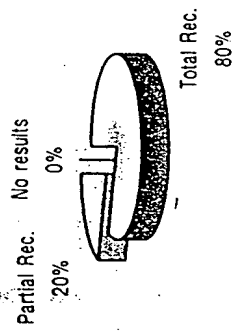

Rhinitis(658)



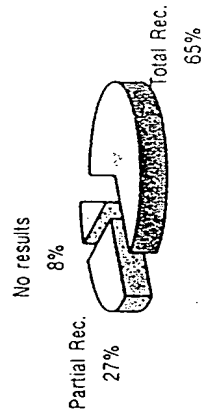

Pharyngitis(755)

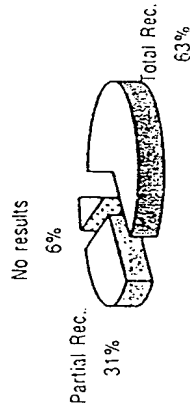

Fig. 7a

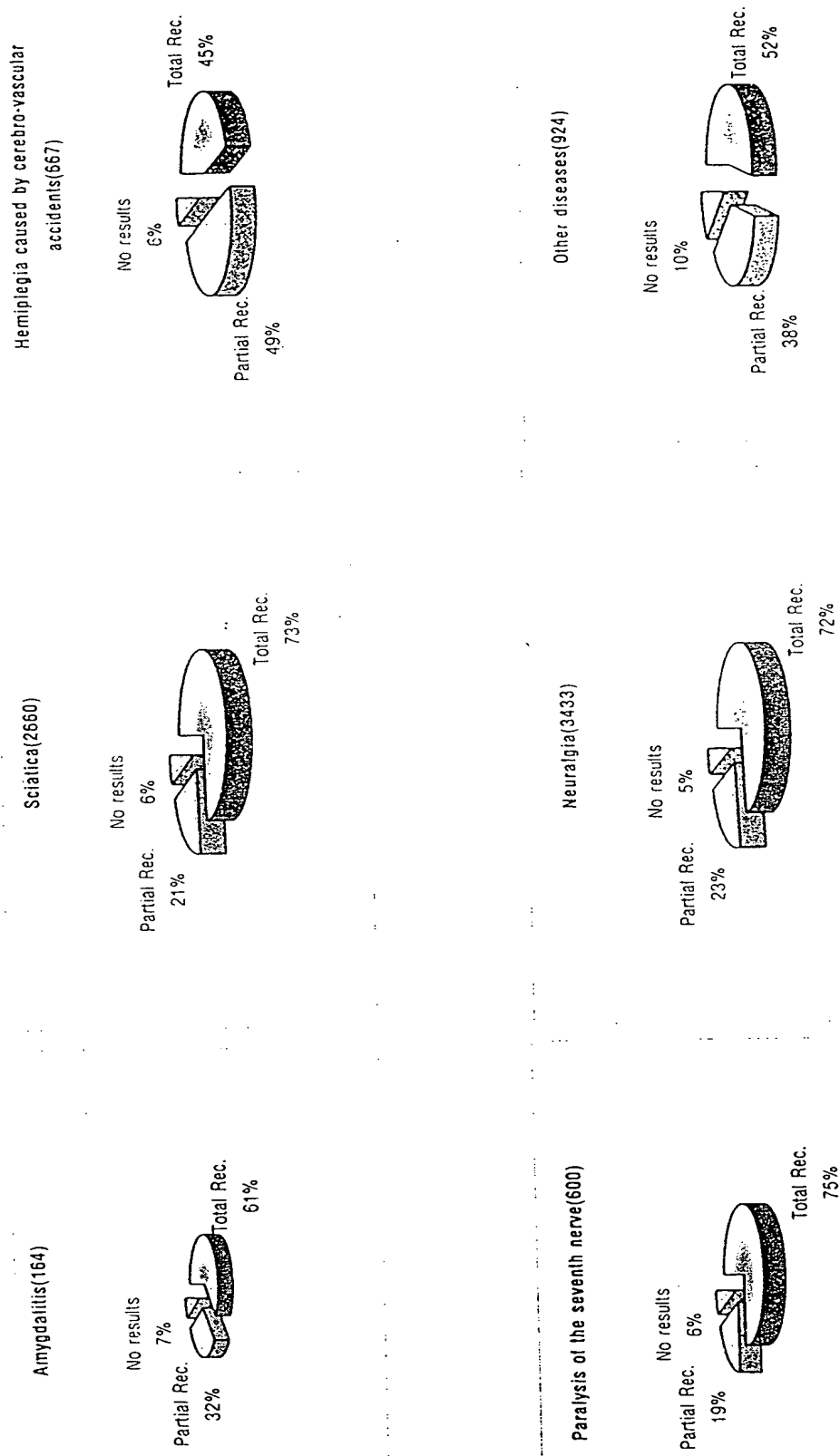

Fig. 7b

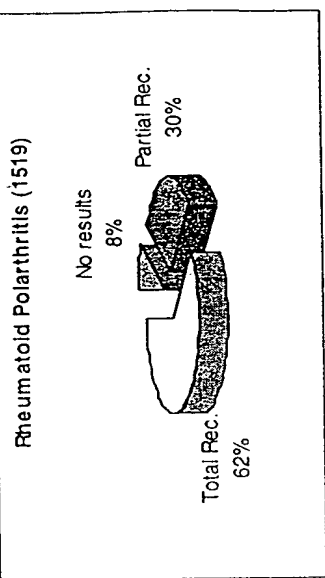

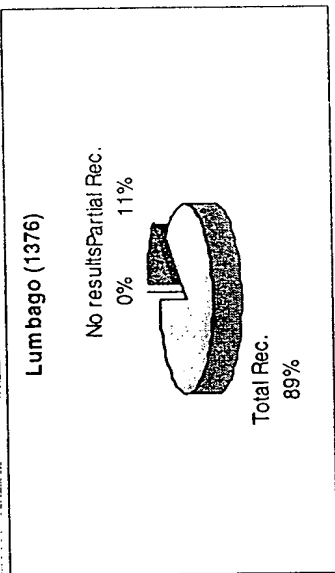

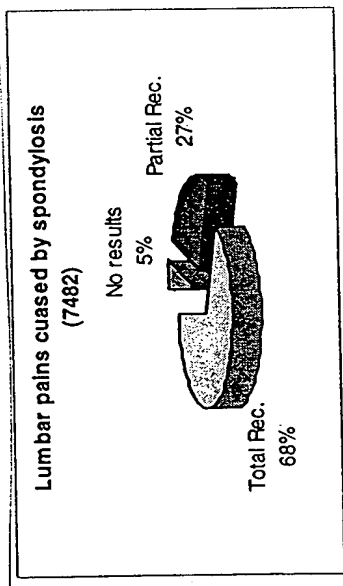

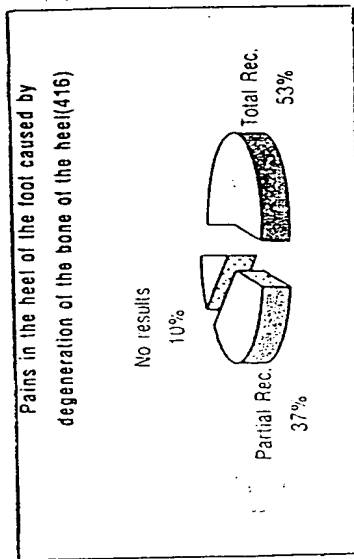

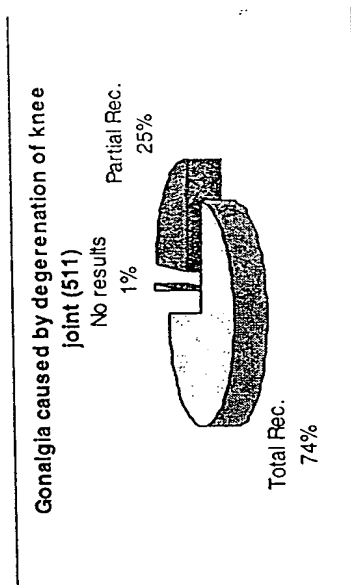

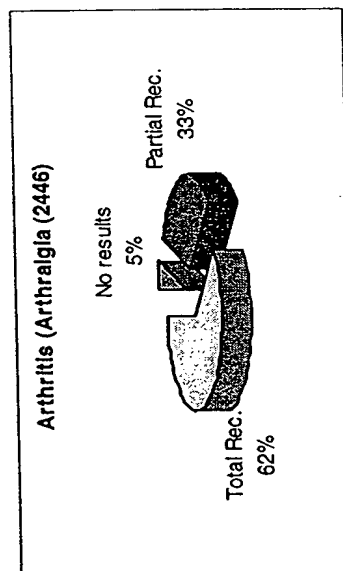

Fig. 7c